

# Lecture - Head Development

From Embryology

## Contents

## Head Development

### Introduction

The face is the anatomical feature which is truly unique to each human, though the basis of its general development is identical for all humans and similar to that seen for other species. The face has a complex origin arising from a number of head structures and sensitive to a number of teratogens during critical periods of its development. The related structures of upper lip and palate significantly contribute to the majority of face abnormalities.

The head and neck structures are more than just the face, and are derived from pharyngeal arches 1 - 6 with the face forming from arch 1 and 2 and the frontonasal prominence. Each arch contains similar Arch components derived from endoderm, mesoderm, neural crest and ectoderm. These components though will form different structures depending on their arch origin. Because the head contains many different structures also review notes on Special Senses), Respiratory, Integumentary (Teeth), Endocrine (thyroid, parathyroid, pituitary, thymus) and Ultrasound- Cleft lip/palate.



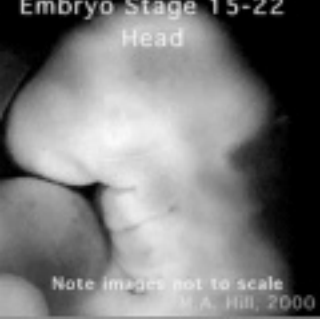


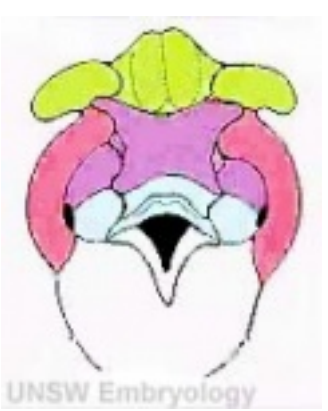
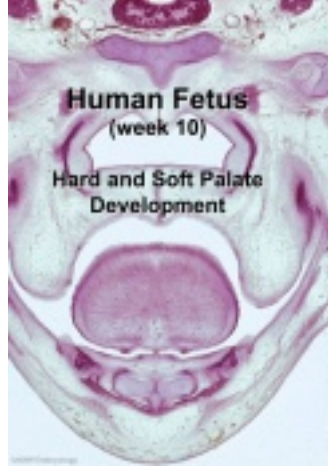
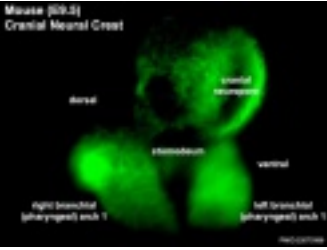

### Lecture Objectives



- Understand the main structures derived from the pharyngeal arches, pouches and clefts.
- Understand the stages and structures involved in the development of the face.
- Understand the development of palate and tongue.
- Briefly understand special sensory early development.
- Briefly understand the abnormal development of the face and palate.



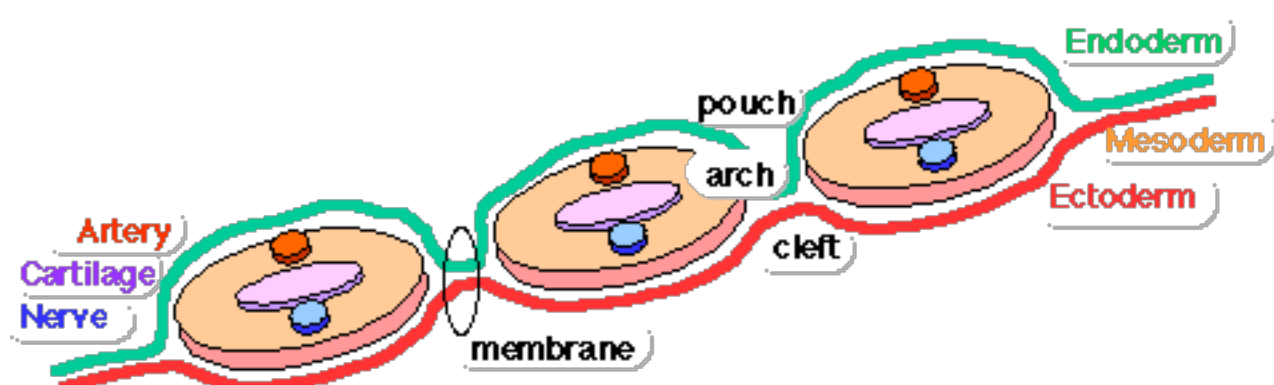

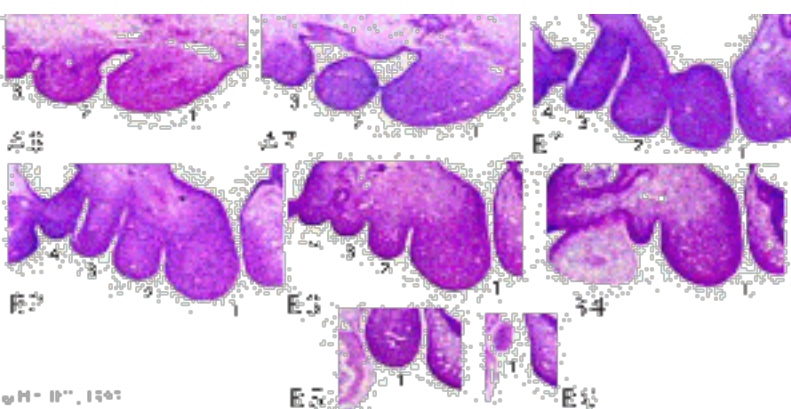

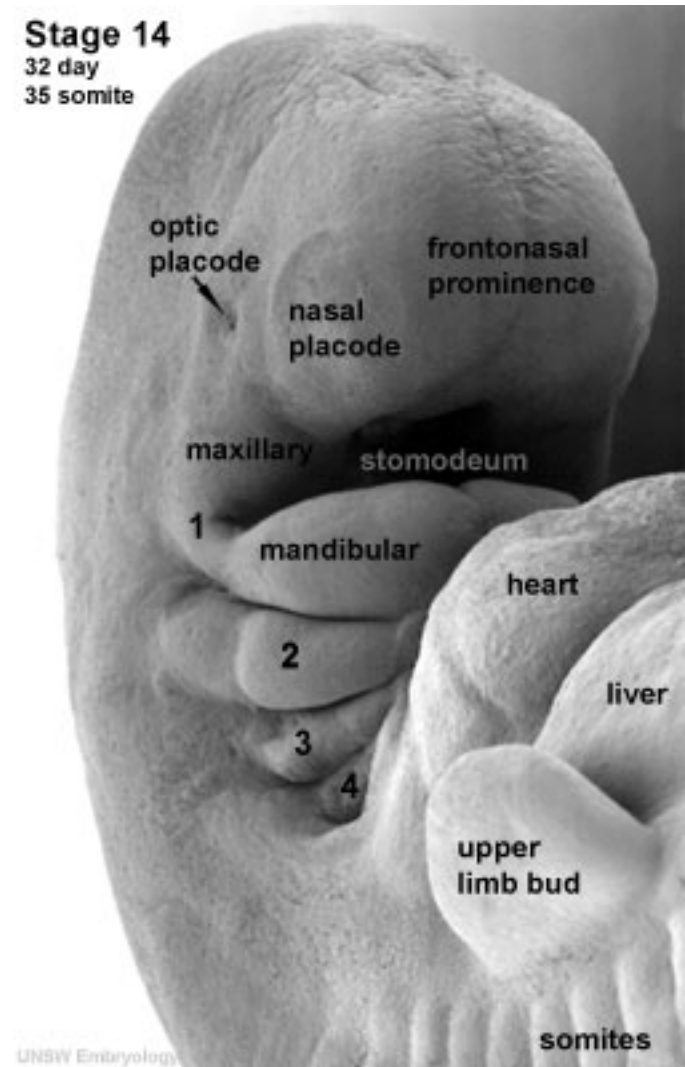

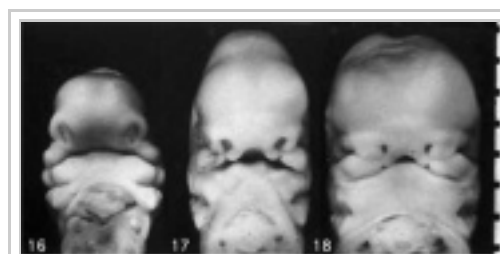

Human face development  
(Week 6 to 7)

# Lecture Resources

[Collapse] Movies					
 <p>UNSW Embryology</p> <p><b>Face Development</b></p> <p>Page   Play</p>	 <p><b>Face Stage 16-18</b></p> <p>Page   Play</p>	 <p>Embryo Stage 15-22 Head</p> <p>Note images not to scale M.A. Hill, 2000</p> <p><b>Head Stage 15-22</b></p> <p>Page   Play</p>	 <p><b>Palate (oral view)</b></p> <p>Page   Play</p>	 <p><b>Palate (front view)</b></p> <p>Page   Play</p>	 <p>UNSW Embryology</p> <p><b>Tongue</b></p> <p>Page   Play</p>
 <p>Human Fetus (week 10) Hard and Soft Palate Development</p> <p><b>Fetal Palate</b></p> <p>Page   Play</p>	 <p>Human Mandible Growth Birth</p> <p><b>Mandible Growth</b></p> <p>Page   Play</p>	 <p>Mouse (P0.5) Cranial Neural Crest</p> <p>Arise ventral right branchial (pharyngeal) arch 1 left branchial (pharyngeal) arch 1 Meckel's cartilage</p> <p><b>Cranial Neural Crest</b></p> <p>Page   Play</p>	 <p>Jumlongras D, et al. (2012) An Evolutionarily Conserved Enhancer Regulates Bmp4 Expression in Developing Incisor and Limb Bud. PLoS ONE 7(6): e38568. (animation based on Fig 3 panel B)</p> <p>Incisor Limb Bud</p> <p><b>Mouse Face Bmp4</b></p> <p>Page   Play</p>		

References	[Collapse]
 <p>Hill, M.A. (2014). <i>UNSW Embryology</i> (14th ed.) Retrieved September 8, 2014, from <a href="http://php.med.unsw.edu.au/embryology">http://php.med.unsw.edu.au/embryology</a></p>	<p><b>Head Links:</b> Introduction   Medicine Lecture   Medicine Lab   <b>Science Lecture</b>   Science Lab   Craniofacial Seminar   Palate   Tongue   Placodes   Skull Development   Head and Face Movies   Abnormalities   Category:Head</p> <div> <b>Historic Embryology [Expand]</b> </div> <ul style="list-style-type: none"> <li>Lecture Archive:</li> </ul>
 <p>Moore, K.L., Persaud, T.V.N. &amp; Torchia, M.G. (2011). <i>The developing human: clinically oriented embryology</i> (9th ed.). Philadelphia: Saunders.</p>	<p>The following chapter links only work with a UNSW connection.</p> <ul style="list-style-type: none"> <li>Chapter 9 – Pharyngeal Apparatus, Face, and Neck (<a href="http://er.library.unsw.edu.au/er/cgi-bin/eraccess.cgi?url=http://www.mdconsult.com/books/page.do?eid=4-u1.0-B978-1-4377-2002-0..00009-6&amp;isbn=978-1-4377-2002-0&amp;uniqId=330028653-2#4-u1.0-B978-1-4377-2002-0..00009-6">http://er.library.unsw.edu.au/er/cgi-bin/eraccess.cgi?url=http://www.mdconsult.com/books/page.do?eid=4-u1.0-B978-1-4377-2002-0..00009-6&amp;isbn=978-1-4377-2002-0&amp;uniqId=330028653-2#4-u1.0-B978-1-4377-2002-0..00009-6</a>)</li> <li>Chapter 18 – Development of Eyes and Ears (<a href="http://er.library.unsw.edu.au/er/cgi-bin/eraccess.cgi?url=http://www.mdconsult.com/books/page.do?eid=4-u1.0-B978-1-4377-2002-0..00018-7&amp;isbn=978-1-4377-2002-0&amp;uniqId=330028653-2#4-u1.0-B978-1-4377-2002-0..00018-7">http://er.library.unsw.edu.au/er/cgi-bin/eraccess.cgi?url=http://www.mdconsult.com/books/page.do?eid=4-u1.0-B978-1-4377-2002-0..00018-7&amp;isbn=978-1-4377-2002-0&amp;uniqId=330028653-2#4-u1.0-B978-1-4377-2002-0..00018-7</a>)</li> </ul>
 <p>Schoenwolf, G.C., Bleyl, S.B., Brauer, P.R. &amp; Francis-West, P.H. (2009). <i>Larsen's human embryology</i> (4th ed.). New York; Edinburgh: Churchill Livingstone.</p>	<p>The following chapter links only work with a UNSW connection.</p> <ul style="list-style-type: none"> <li>Chapter 16 - Development of the Pharyngeal Apparatus and Face (<a href="http://er.library.unsw.edu.au/er/cgi-bin/eraccess.cgi?url=http://www.mdconsult.com/books/linkTo?type=bookPage&amp;isbn=978-0-443-06811-9&amp;eid=4-u1.0-B978-0-443-06811-9..10016-8">http://er.library.unsw.edu.au/er/cgi-bin/eraccess.cgi?url=http://www.mdconsult.com/books/linkTo?type=bookPage&amp;isbn=978-0-443-06811-9&amp;eid=4-u1.0-B978-0-443-06811-9..10016-8</a>)</li> <li>Chapter 17 - Development of the Ears and Eyes (<a href="http://er.library.unsw.edu.au/er/cgi-bin/eraccess.cgi?url=http://er.library.unsw.edu.au/er/cgi-bin/eraccess.cgi?url=http://www.mdconsult.com/books/linkTo?type=bookPage&amp;isbn=978-0-443-06811-9&amp;eid=4-u1.0-B978-0-443-06811-9..10017-X">http://er.library.unsw.edu.au/er/cgi-bin/eraccess.cgi?url=http://er.library.unsw.edu.au/er/cgi-bin/eraccess.cgi?url=http://www.mdconsult.com/books/linkTo?type=bookPage&amp;isbn=978-0-443-06811-9&amp;eid=4-u1.0-B978-0-443-06811-9..10017-X</a>)</li> </ul>
Other Online Respiratory Resources	<ul style="list-style-type: none"> <li><b>Anatomy of the Human Body</b> 1918 Henry Gray The Respiratory Apparatus</li> <li><b>Developmental Biology</b> 8e Online Lung Branching Morphogenesis (<a href="http://8e.devbio.com/article.php?ch=15&amp;id=157">http://8e.devbio.com/article.php?ch=15&amp;id=157</a>)</li> </ul>

ECHO360 Recording [Expand]

## Animation of Face Development

### Development of the Face

This animation shows a ventral view of development of the human face from approximately week 5 through to neonate.

The separate embryonic components that contribute to the face have been colour coded.

- **Frontonasal Prominence (white)**
- **Frontonasal Prominence - Lateral nasal (purple)**
- **Frontonasal Prominence - Medial nasal (green)**
- **Pharyngeal Arch 1 - Maxillary prominence (yellow)**
- **Pharyngeal Arch 1 - Mandibular prominence (orange)**
- **Stomodeum (black)**

The stomodeum is the primordial mouth region and a surface central depression lying between the forebrain bulge and the heart bulge. At the floor of the stomodeum indentation is the buccopharyngeal membrane (oral membrane).

Note the complex origin of the maxillary region (upper jaw) requiring the fusion of several embryonic elements, abnormalities of this process lead to cleft lip and cleft palate.

See also the movie (Quicktime | Flash) showing a similar view of human embryo faces between Carnegie stage 16 to 18.



[Click Here](#) to play on mobile device

## Week 3

### Buccopharyngeal Membrane

These images of the Stage 11 embryo show the breakdown of the buccopharyngeal membrane.



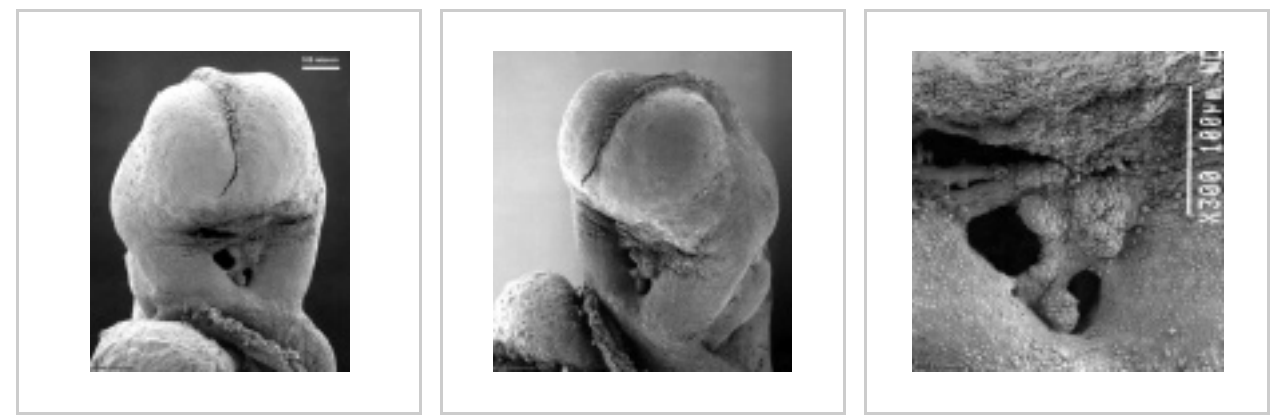

Low power ventral view of the Buccopharyngeal Membrane

Higher power ventrolateral view of the Buccopharyngeal Membrane

Close up view of the degenerating Buccopharyngeal Membrane

### The Pharynx



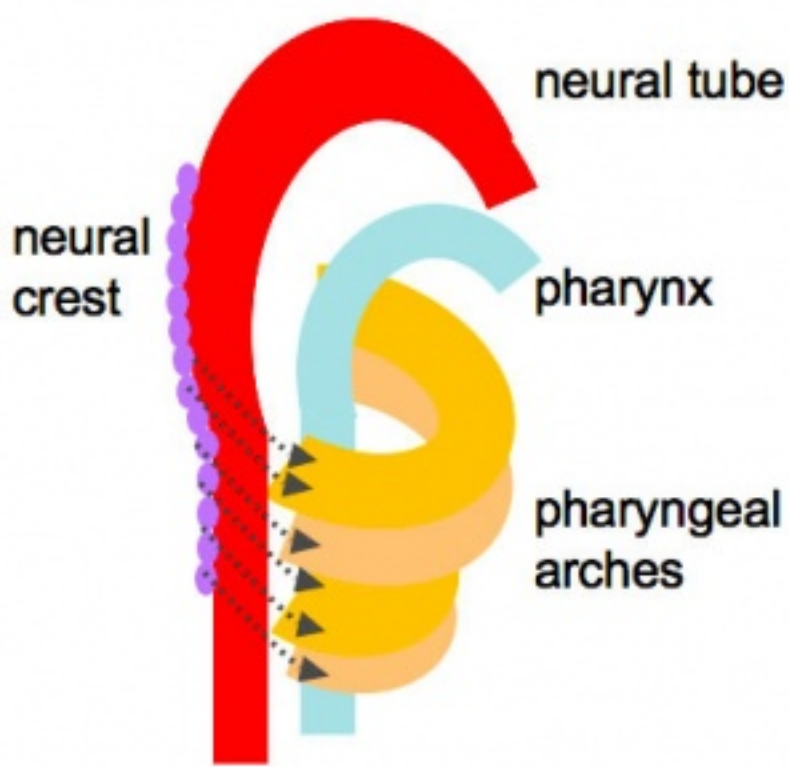

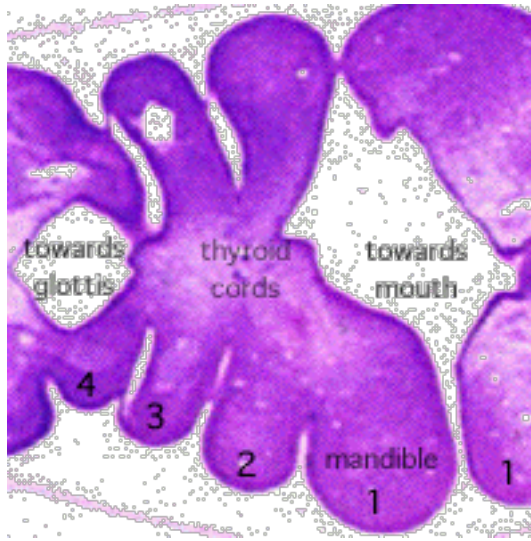

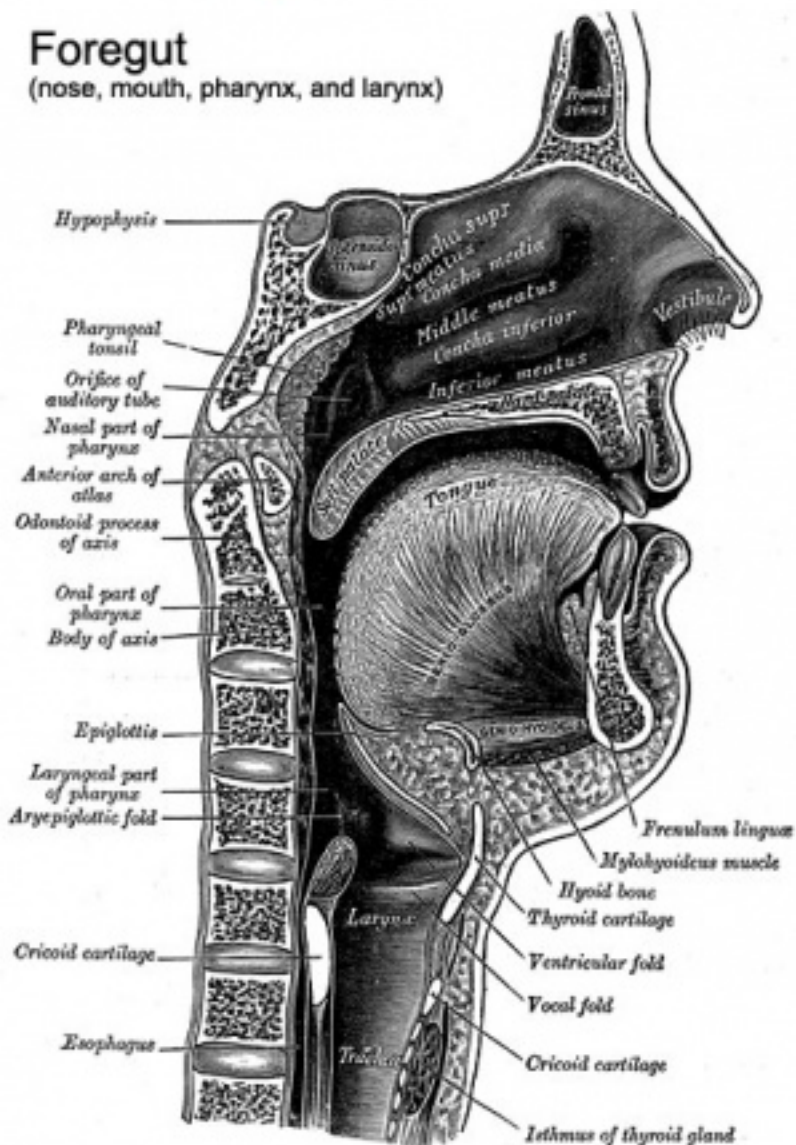

The cavity within the pharyngeal arches forms the pharynx.

- begins at the buccopharyngeal membrane (oral membrane), apposition of ectoderm with endoderm (no mesoderm between)
- expands behind pharyngeal arches
- narrows at glottis and bifurcation of gastrointestinal (oesophagus) and respiratory (trachea) systems
- regions on roof, walls and floor have important contributions to endocrine in oral and neck regions
- also contributes to tongue development

## Week 4

### Pharyngeal Arch Components



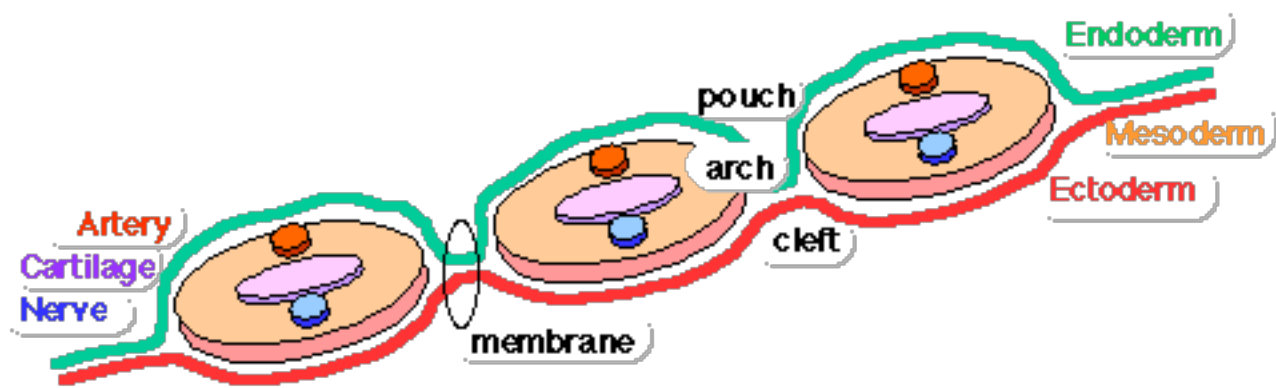

Major features to identify for each: **arch**, **pouch**, **groove** and **membrane**. Contribute to the formation of head and neck and in the human appear at the 4th week. The first arch contributes the majority of upper and lower jaw structures.

## Pharyngeal Arch Development

- branchial arch (Greek. *branchia* = gill)
- arch consists of all 3 trilaminar embryo layers
- ectoderm- outside
- mesoderm- core of mesenchyme
- endoderm- inside

## Neural Crest

- Mesenchyme invaded by neural crest generating connective tissue components
- cartilage, bone, ligaments
- arises from midbrain and hindbrain region

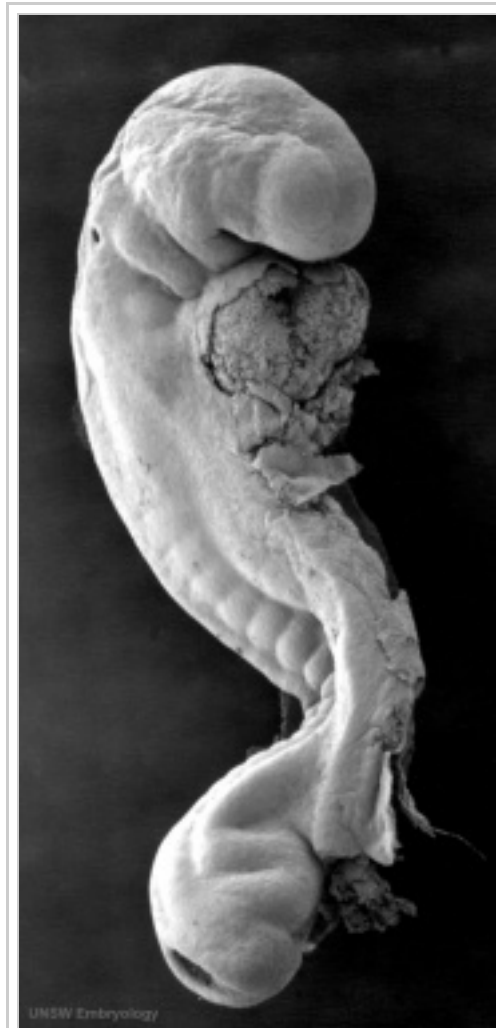

Week 4 (stage 12)



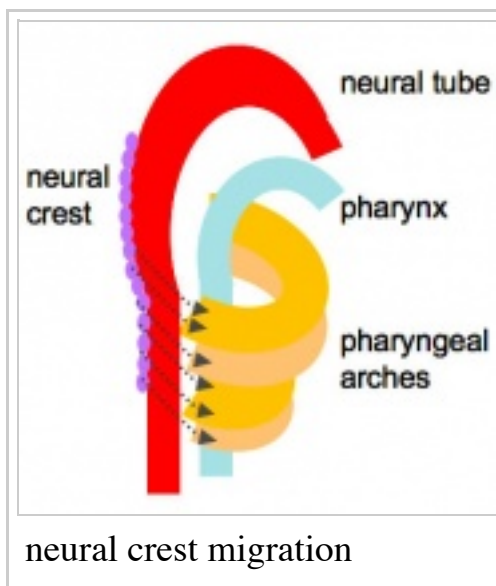

neural crest migration

Chicken embryo sequence shows the migration of DiI-labeled neural crest cells towards the branchial arches as the embryo. White rings indicate migration of individual cells. Each image represents 10 confocal sections separated by 10 microns.



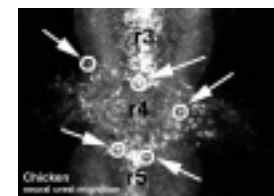

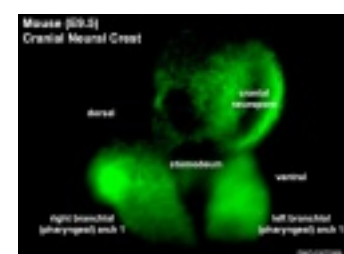

## Cranial Neural Crest

## Arch Features

Each arch contains: artery, cartilage, nerve, muscular component

Arches and Pharynx Form the face, tongue, lips, jaws, palate, pharynx and neck cranial nerves, sense organ components, glands

- Humans have 5 arches - 1, 2, 3, 4, 6 (Arch 5 does not form or regresses rapidly)
- form in rostro-caudal sequence, Arch 1 to 6 (from week 4 onwards)
- arch 1 and 2 appear at time of closure of cranial neuropore

- Face - mainly arch 1 and 2
- Neck components - arch 3 and 4 (arch 4 and 6 fuse)

- **arch** - the entire structure
- **groove** - (cleft) externally separates each arch (only first pair persist as external auditory meatus)
- **pouch** - internally separates each arch (pockets out from the pharynx)
- **membrane** - ectoderm and endoderm contact regions (only first pair persist as tympanic membrane )

**Pharyngeal Arch 1** (Mandibular Arch) has 2 prominences

- smaller upper- maxillary forms maxilla, zygomatic bone and squamous part of temporal
- larger lower- mandibular, forms mandible

**Pharyngeal Arch 2** (Hyoid Arch)

- forms most of hyoid bone

**Arch 3 and 4**

- neck structures

## Arch Arteries

- Arch 1 - mainly lost, form part of maxillary artery
- Arch 2 - stapedial arteries
- Arch 3 - common carotid arteries, internal carotid arteries
- Arch 4 - left forms part of aortic arch, right forms part right subclavian artery
- Arch 6 - left forms part of left pulmonary artery , right forms part of right pulmonary artery

placental vein -> liver -> heart -> truncus arteriosus -> aortic sac -> **arch arteries** -> dorsal aorta -> placental artery



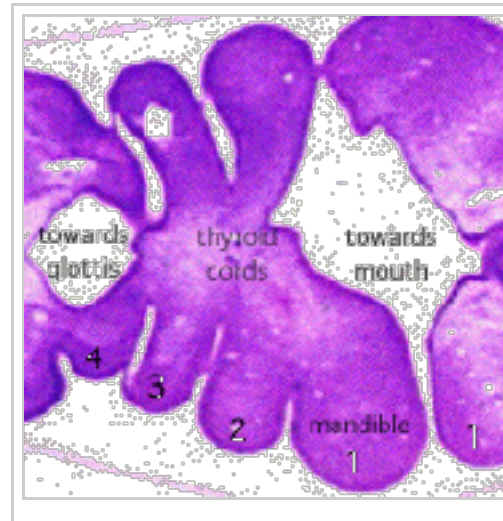

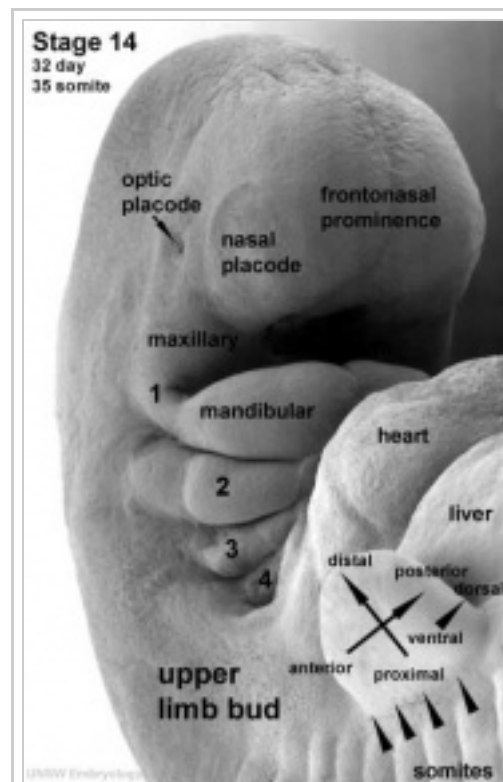

Pharyngeal arches Week 5  
(Stage 14 sensory)



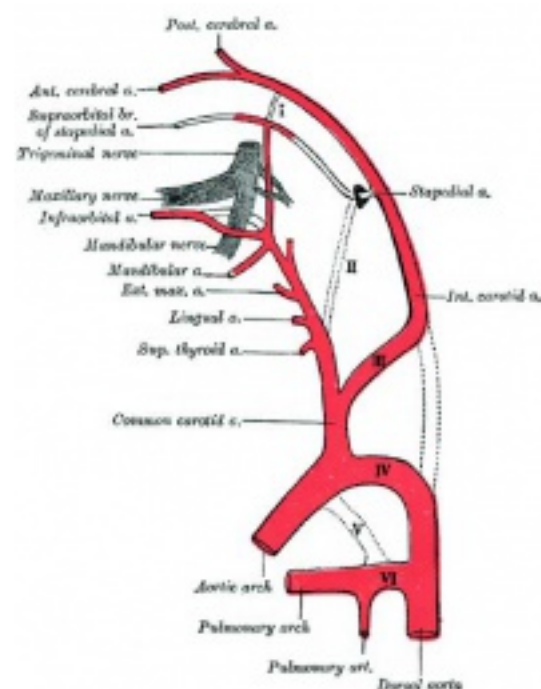

Arch artery fates

# Arch Cartilage



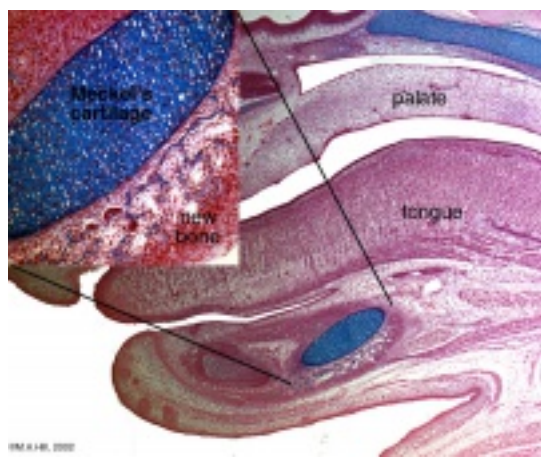

Meckel's cartilage, first pharyngeal arch

- Arch 1 - Meckel's cartilage, horseshoe shaped
  - dorsal ends form malleus and incus
  - midpart forms ligaments (ant. malleus, sphenomandibular)
  - ventral part forms mandible template



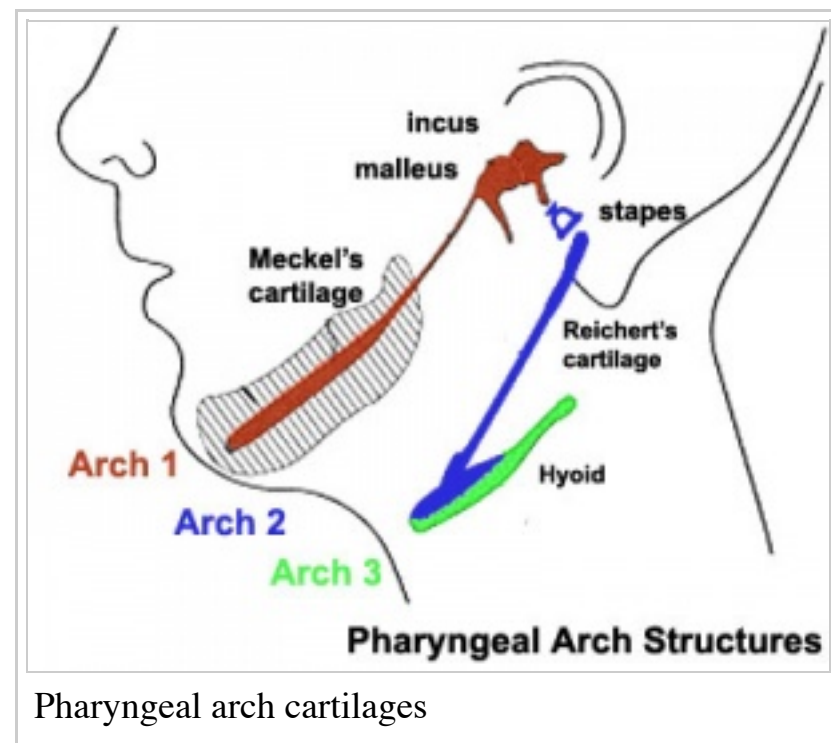

Pharyngeal arch cartilages

- Arch 2 - Reichert's cartilage
  - dorsal ends form stapes and Temporal bone styloid process
  - ventral part ossifies to form hyoid bone components
  - lesser cornu and superior body
- Arch 3- forms greater cornu and inferior part of hyoid
- Arch 4&6- form laryngeal cartilages, except epiglottis (from hypobranchial eminence)

## Arch Muscle

- Arch 1 - muscles of mastication, mylohyoid, tensor tympanic, ant. belly digastric
- Arch 2 - muscles of facial expression, stapedius, stylohyoid, post. belly digastric
- Arch 3 - stylopharyngeus
- Arch 4&6 - cryothyroid, pharynx constrictors, larynx muscles, oesophagus (st. muscle)

## Arch Nerve

- Arch 1 - CN V trigeminal, caudal 2/3 maxillary and mandibular, cranial 1/3 sensory nerve of head and neck, mastication motor
- Arch 2 - CN VII facial
- Arch 3 - CN IX glossopharyngeal
- Arch 4&6 - CN X vagus, arch 4- superior laryngeal, arch 6- recurrent laryngeal

## Arch Pouches

- Arch 1 - elongates to form **tubotympanic recess**, tympanic cavity, mastoid antrum, eustachian tube
- Arch 2 - forms **tonsillar sinus**, mostly obliterated by palatine tonsil
- Arch 3 - forms **inferior parathyroid** and **thymus**
- Arch 4 - forms **superior parathyroid**, parafollicular cells of thyroid

## Endocrine

Note endocrine development will be covered in detail in a later lecture.

## Thyroid Gland

- not a pouch structure
- first endocrine organ to develop day 24

- from floor of pharynx
- descends thyroglossal duct (which closes)
- upper end at foramen cecum



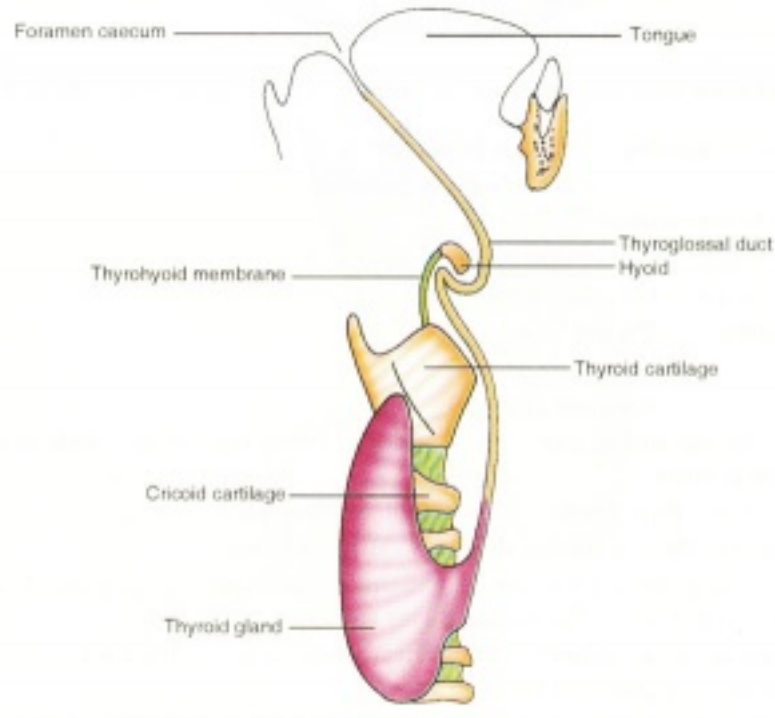

## Anterior Pituitary

- not a pouch structure
- boundary epitheilal ectoderm in the roof of the pharynx
- forms a pocket (Rathke's pouch) that comes into contact with the ectoderm of developing brain.
  - Rathke's pouch is named after German embryologist and anatomist Martin Heinrich Rathke (1793 — 1860).

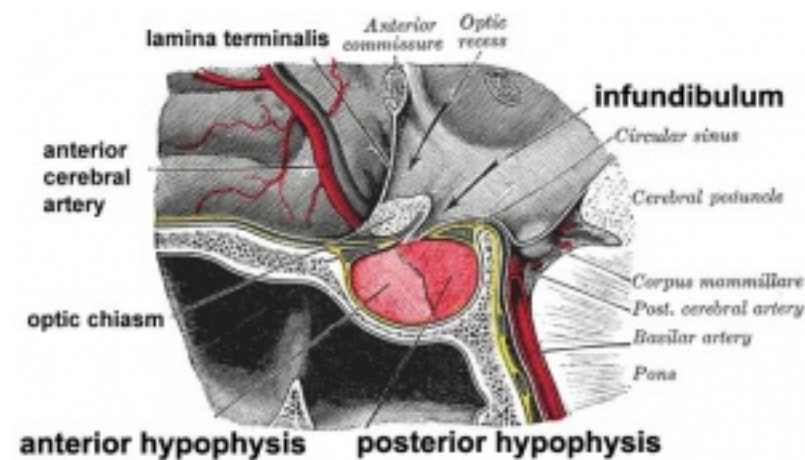

## Face Development

Begins week 4 centered around stomodeum, external depression at oral membrane

5 initial primordia from neural crest mesenchyme (week 4)

- **single frontonasal prominence (FNP)** - forms forehead, nose dorsum and apex
  - nasal placodes develop later bilateral, pushed medially
- **paired maxillary prominences** - form upper cheek and upper lip
- **paired mandibular prominences** - lower cheek, chin and lower lip



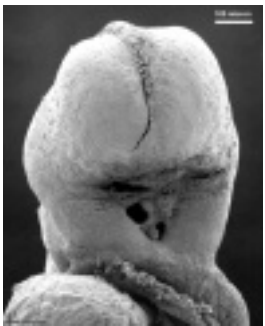

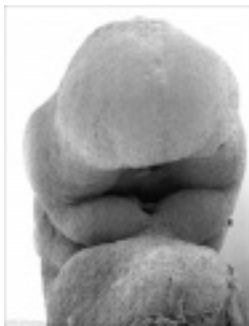

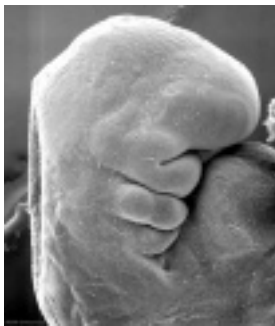

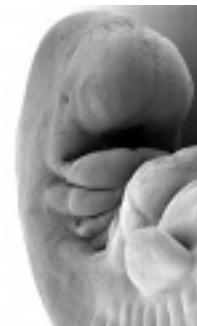

Stage 11 (25 days)

Stage 12 (26 days)

Stage 13 (28 days)

Stage 14 (32 days)

Week 4 onward | Week 6-7

## Head/Skull

- Cranium (Neurocranium) surrounds brain.
  - dermatocranium (membranous) - skull calvarial vault develops from **intramembranous ossification**
  - chondrocranium (cartilaginous) - skull base develops from **endochondral ossification**
  - 8 bones - occipital, 2 parietals, frontal, 2 temporals, sphenoidal, ethmoidal.

- Face (Viscerocranium) development of the facial bones
  - 14 bones - 2 nasals, 2 maxillæ, 2 lacrimals, 2 zygomatics, 2 palatines, 2 inferior nasal conchæ, vomer, mandible.

Calveria - bone has no cartilage (direct ossification of mesenchyme)

- bones do not fuse, fibrous sutures
- allow distortion to pass through birth canal
  - allow growth of the brain
- 6 fontanelles - posterior closes at 3 months, anterior closes at 18 months



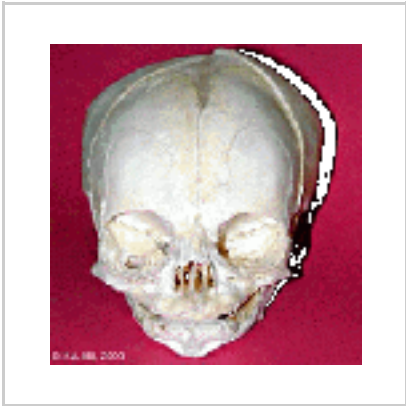

Skull anterior (anterior fontenelle, sutures, mandible)



Skull\_superior (anterior fontenelle, sutures)



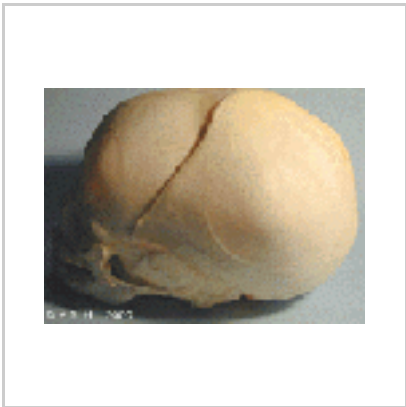

Skull lateral view ( suture, mandible)



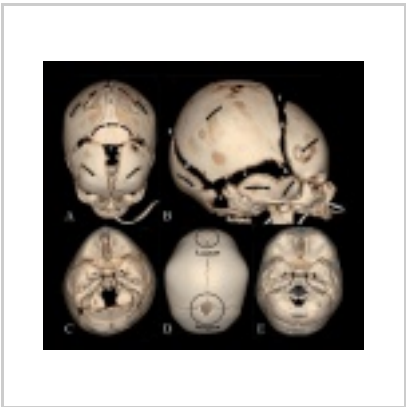

Developing overview CT



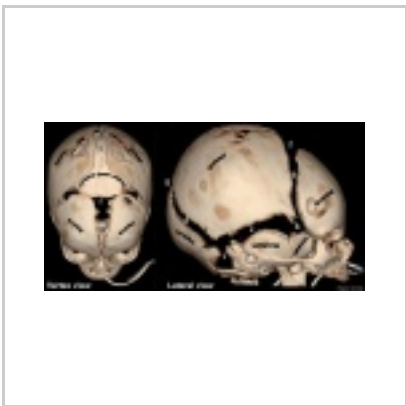

Developing vertex and lateral CT

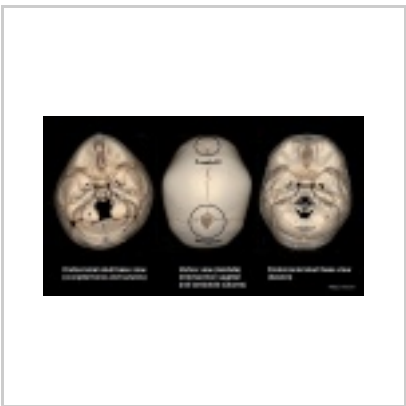

Developing endocranial and vertex CT

Links: Skull Development

# Sensory Placodes

- Sensory development will be covered in detail in a later lecture.
- During week 4 a series of thickened surface ectodermal patches form in pairs rostro-caudally in the head region.
- Recent research suggests that all sensory placodes may arise from common panplacodal primordium origin around the



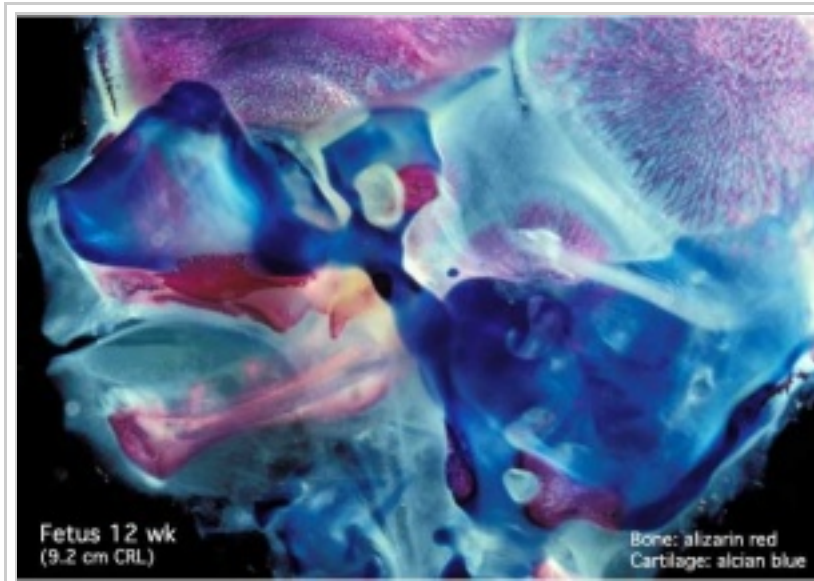

Fetal skull (week 12)



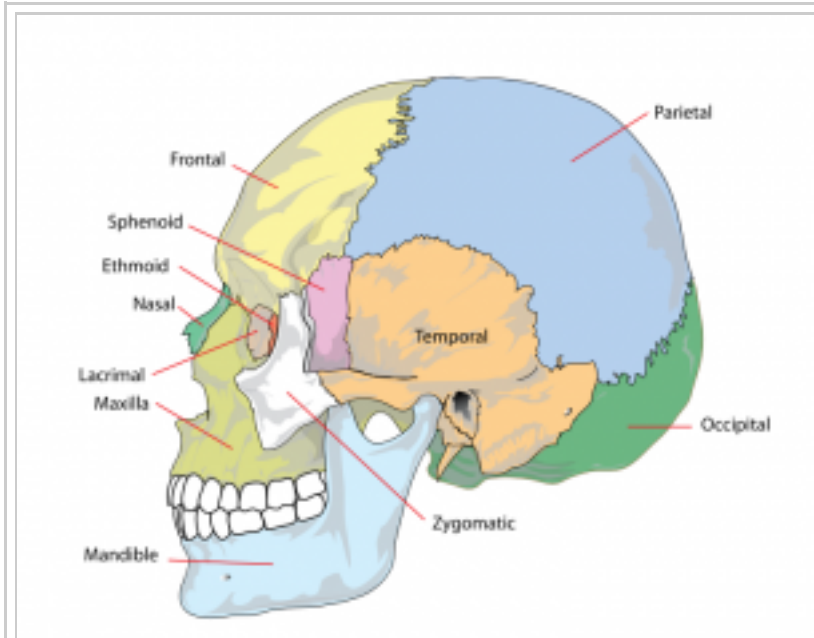

Adult skull



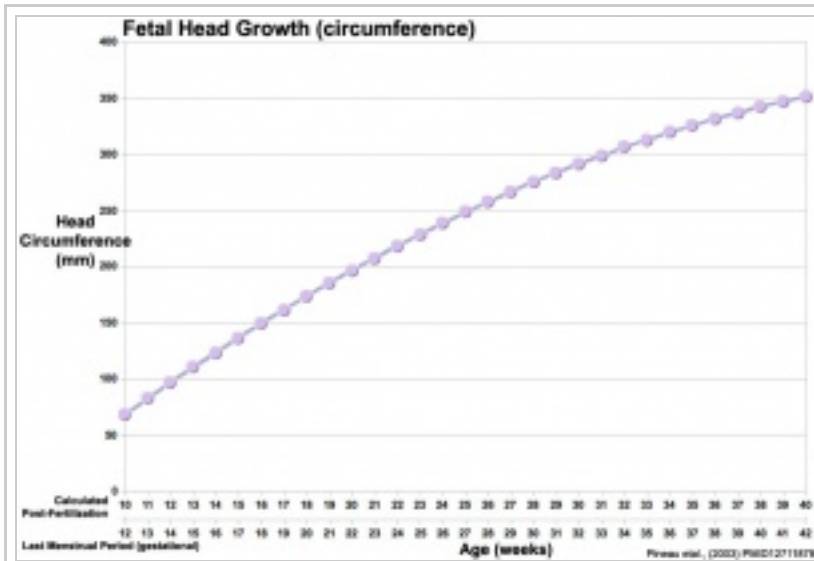

Fetal head growth circumference

neural plate, and then differentiate to eventually have different developmental fates.

- These sensory placodes will later contribute key components of each of our special senses (vision, hearing and smell). Other species have a number of additional placodes which form other sensory structures (fish, lateral line receptor). Note that their initial position on the developing head is significantly different to their final position in the future sensory system

## Otic Placode

- Carnegie stage 12 still visible on embryo surface.
- Carnegie stage 13/14 embryo (shown below) the otic placode has sunk from the surface ectoderm to form a hollow epithelial ball, the otocyst, which now lies beneath the surface surrounded by mesenchyme (mesoderm). The epithelia of this ball varies in thickness and has begun to distort, it will eventually form the inner ear membranous labyrinth.



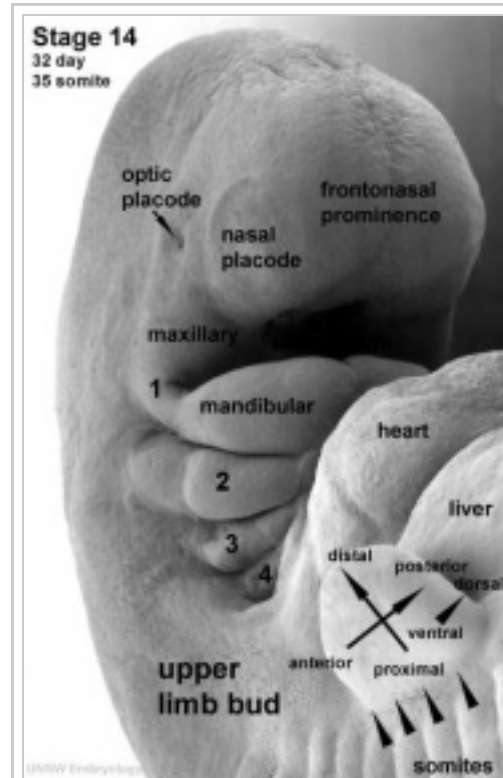

Stage 14 sensory placodes



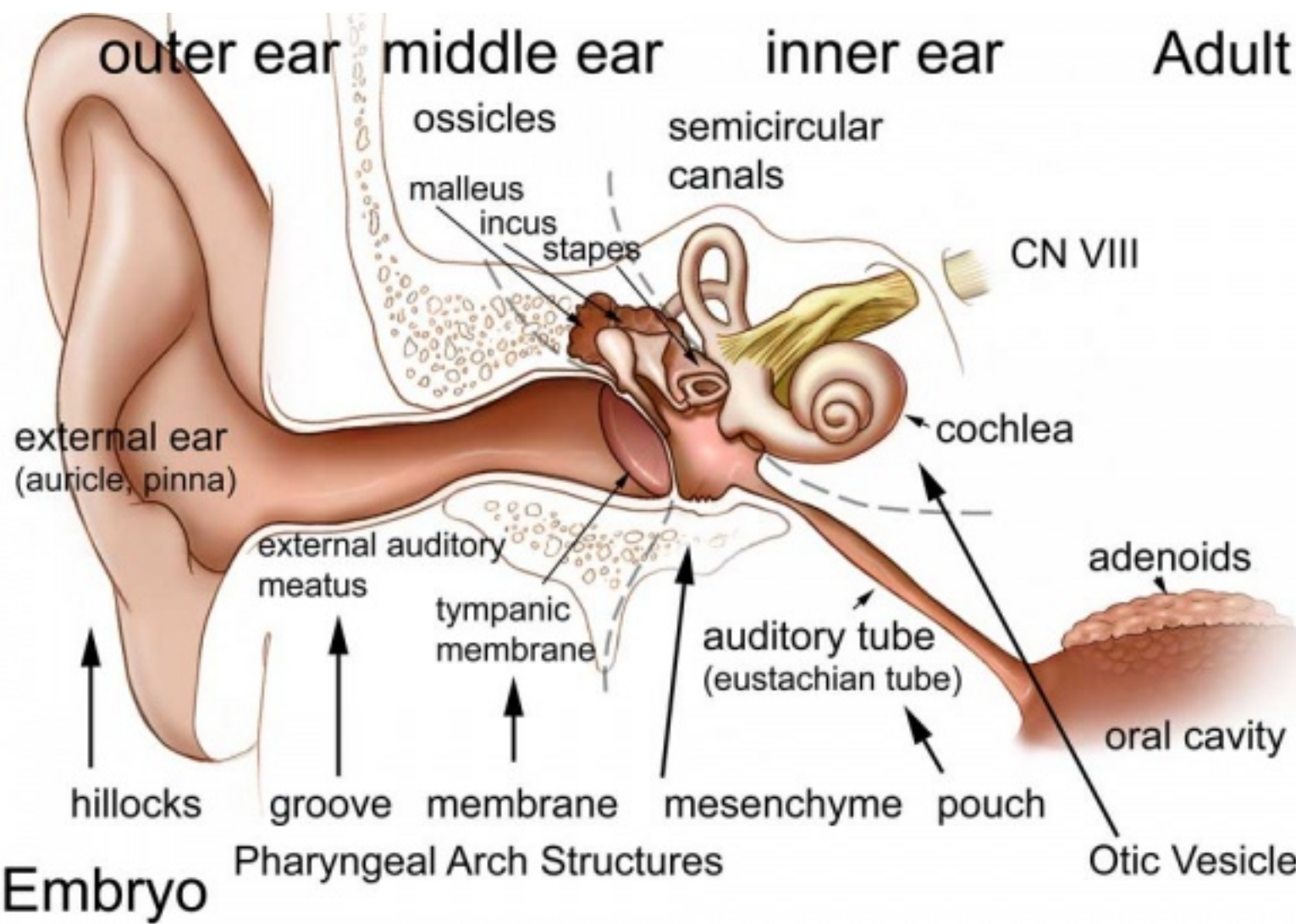

## Lens Placode

- (optic placode) lies on the surface, adjacent to the outpocketing of the nervous system (which will form the retina) and will form the lens.

## Nasal Placode

- Has 2 components (medial and lateral) and will form the nose and olfactory epithelium.

## Head Growth

- continues postnatally - fontanelle allow head distortion on birth and early growth
- bone plates remain unfused to allow growth, puberty growth of face



# Palate

The palate has both an embryonic and fetal developmental component.

## Embryonic

Primary palate, fusion in the human embryo between week 6-7 (stage 17 and 18, GA Week 8-9), from an epithelial seam to the mesenchymal bridge.

### Phases of Primary Palate Formation

Carnegie stages 17 to 18

(epithelial seam to mesenchymal bridge)

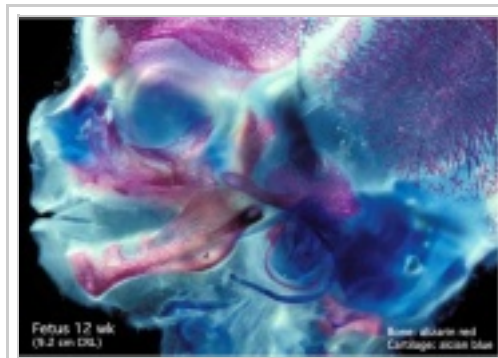

Fetal Head (12 weeks)  
showing bone and cartilage



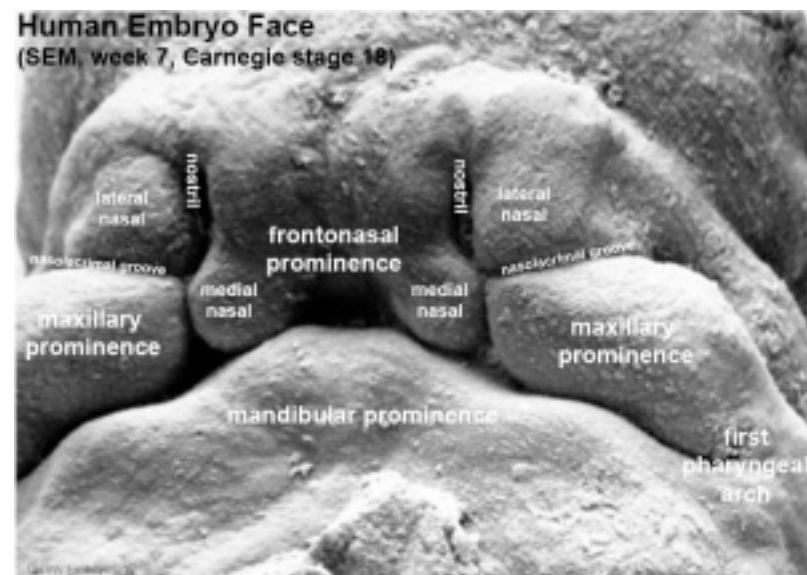

## Fetal

Secondary palate, fusion in the human embryo in week 9 (GA week 11). This requires the early palatal shelves growth, elevation and fusion during the early embryonic period. The fusion event is to both each other and the primary palate. palatal shelf elevation | secondary palate



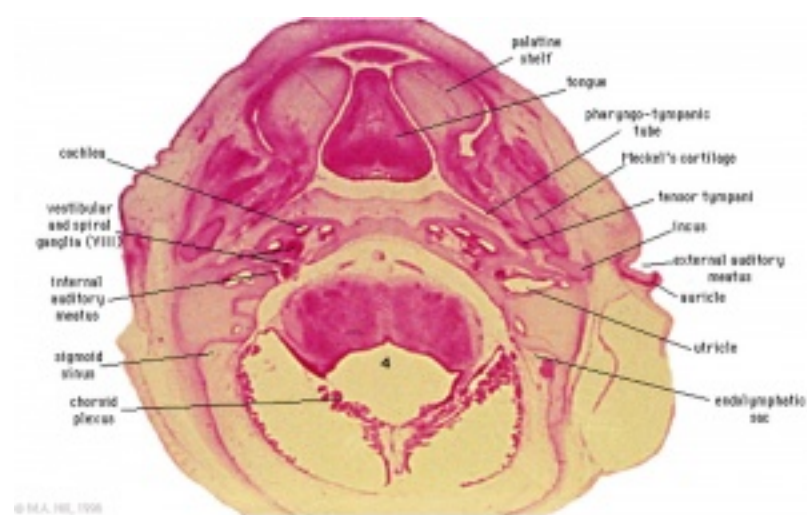

Week 8 palatal shelves

## Tongue Development



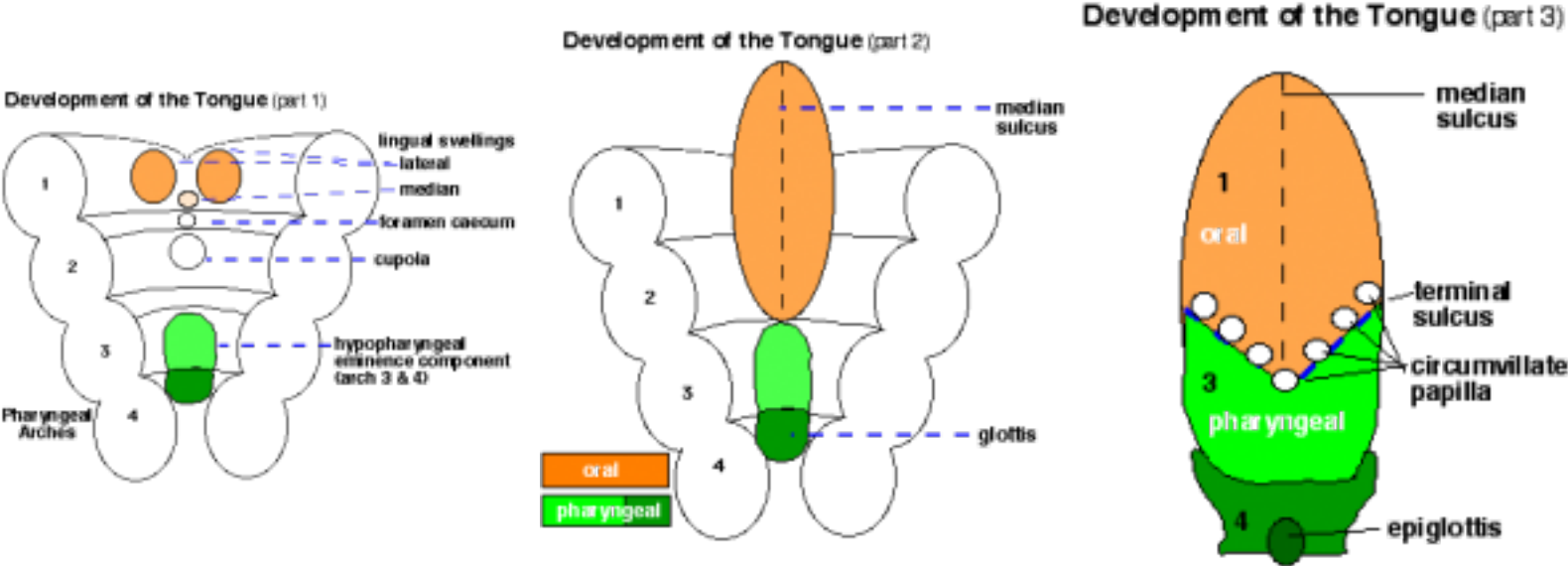

- Ectoderm of the first arch surrounding the stomodeum forms the epithelium lining the buccal cavity.
- Also the salivary glands, enamel of the teeth, epithelium of the body of the tongue.
  - As the tongue develops "inside" the floor of the oral cavity, it is not readily visible in the external views of the embryonic (Carnegie) stages of development.

Contributions from all arches, which changes with time, begins as swelling rostral to foramen cecum, **median tongue bud**

- Arch 1 - oral part of tongue (ant 3/2)
- Arch 2 - initial contribution to surface is lost
- Arch 3 - pharyngeal part of tongue (post 1/3)
- Arch 4 - epiglottis and adjacent regions

tongue development animation

## Tongue Muscle

- Tongue muscles originate from the somites. Tongue muscles develop before masticatory muscles and is completed by birth.
- Masticatory muscles originate from the somitomeres. These muscles develop late and are not complete even at birth.

## Salivary Glands

- epithelial buds in oral cavity (wk 6-7) extend into mesenchyme
- parotid, submandibular, sublingual



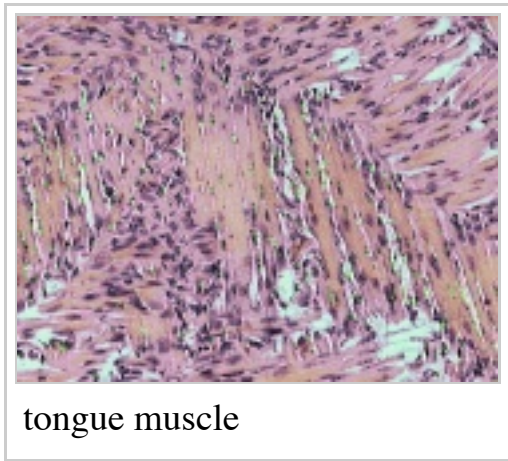

## Abnormalities

### Cleft Lip and Palate



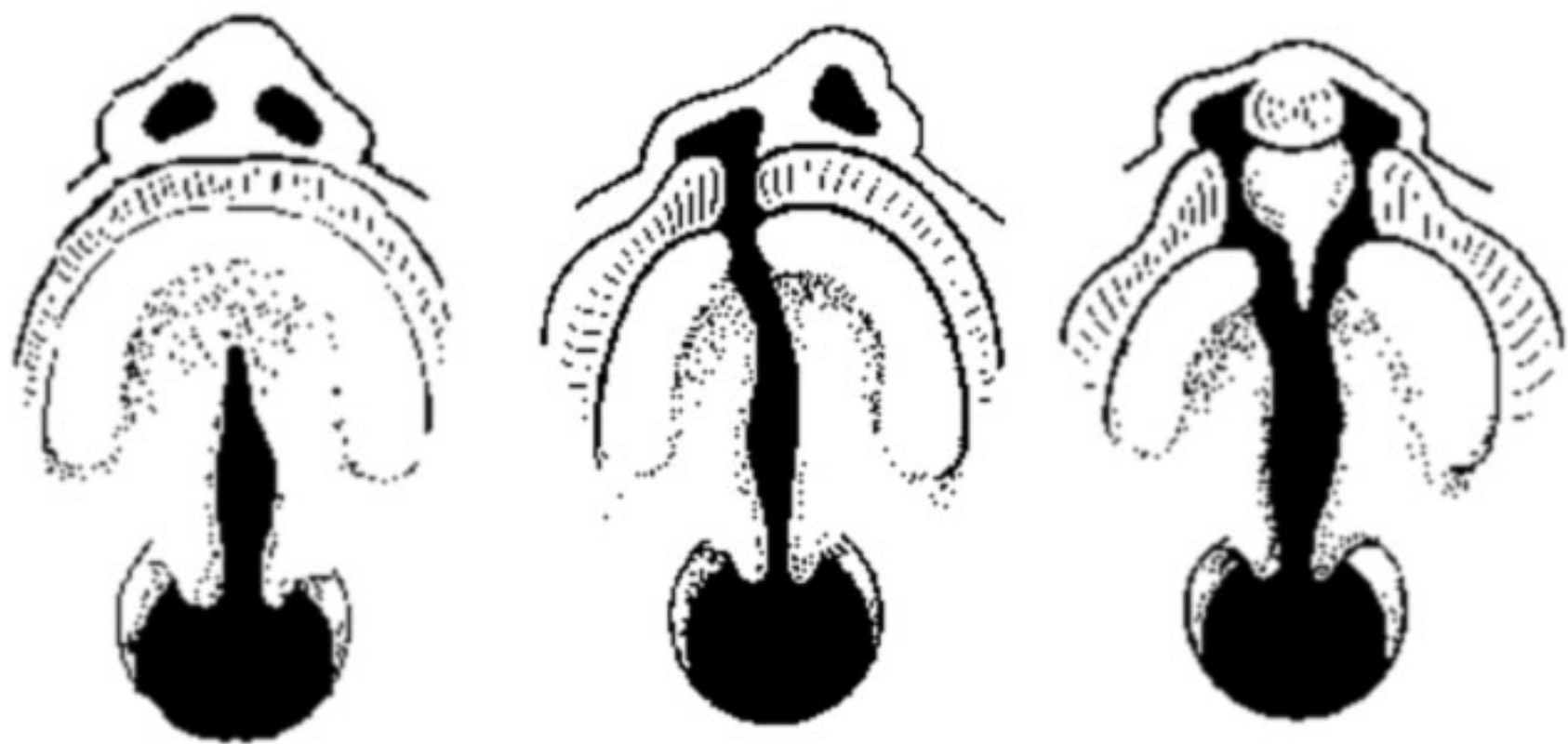

cleft palate	unilateral cleft lip and palate	bilateral cleft lip and palate
--------------	---------------------------------	--------------------------------

- 300+ different abnormalities, different cleft forms and extent, upper lip and ant. maxilla, hard and soft palate

## Victoria

The ten most frequently reported birth defects in Victoria between 2003-2004.

1. Hypospadias
2. Obstructive Defects of the Renal Pelvis or Obstructive Genitourinary Defects
3. Ventricular Septal Defect
4. Congenital Dislocated Hip
5. Trisomy 21 or Down syndrome
6. Hydrocephalus
7. Cleft Palate
8. Trisomy 18 or Edward Syndrome - multiple abnormalities of the heart, diaphragm, lungs, kidneys, ureters and palate 86% discontinued.
9. Renal Agenesis/Dysgenesis - reduction in neonatal death and stillbirth since 1993 may be due to the more severe cases being identified in utero and being represented amongst the increased proportion of terminations (approximately 31%).
10. Cleft Lip and Palate - occur with another defect in 33.7% of cases.

**Statistics [Expand]**

## Cleft Palate

- Cleft palate has the International Classification of Diseases code 749.0.
- In Australia the national rate (1982-1992) for this abnormality in births was 4.8 - 6/10,000 births, which represented 1,530 infants 5.5% were stillborn and 11.5% liveborn died during neonatal period and slightly more common in twin births than singleton.

## Cleft Lip

- The International Classification of Diseases code 749.1 for isolated cleft lip and 749.2 for cleft lip with cleft palate.
- In Australia the national rate (1982-1992) for this abnormality was 8.1 - 9.9 /10,000 births. Of 2,465 infants 6.2% were stillborn and 7.8% liveborn died during neonatal period and the rate was similar in singleton and twin births.

**Links:** Palate Development

## First Arch Syndrome

There are 2 major types of associated first arch syndromes, Treacher Collins (Mandibulofacial dysostosis) and Pierre Robin (Pierre Robin complex or sequence), both result in extensive facial, sensory and palate abnormalities.

## DiGeorge Syndrome

- absence of thymus and parathyroid glands, 3rd and 4th pouch do not form
- disturbance of cervical neural crest migration

## Cysts

- Many different types

## Facial Clefts

extremely rare

- Holoprosencephaly - shh abnormality

## Maternal Effects



- Retinoic Acid - present in skin ointments
- 1988 associated with facial developmental abnormalities

## Fetal Alcohol Syndrome



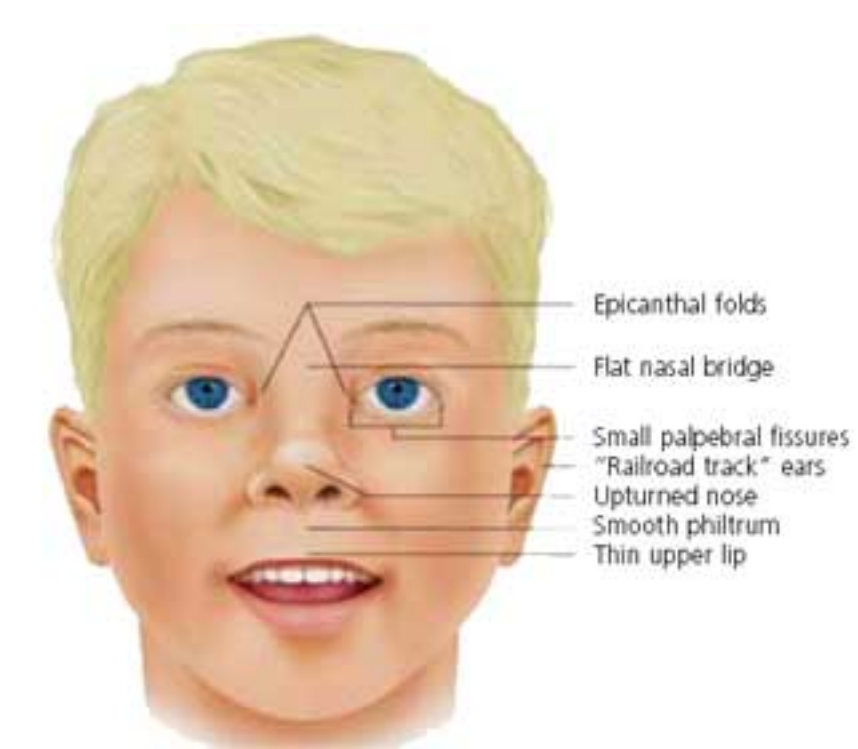

Due to alcohol in early development (week 3+) leading to both facial and neurological abnormalities

- lowered ears, small face, mild+ retardation
- Microcephaly - leads to small head circumference
- Short Palpebral fissure - opening of eye
- Epicanthal folds - fold of skin at inside of corner of eye
- Flat midface
- Low nasal bridge
- Indistinct Philtrum - vertical grooves between nose and mouth
- Thin upper lip
- Micrognathia - small jaw

Exposure of embryos in vitro to ethanol simulates premature differentiation of prechondrogenic mesenchyme of the facial primordia (1999)

**Links:** Fetal Alcohol Syndrome

## Table - Structures derived from Arches

Arch	Nerve	Skeletal Structures	Muscles	Ligaments
1 (maxillary/mandibular)	trigeminal (V)	mandible, maxilla, malleus, incus		ant lig of malleus, sphenomandibular ligament
2 (hyoid)	facial (VII)	stapes, styloid process, lesser cornu of hyoid, upper part of body of hyoid bone		stylohyoid ligament
3	glossopharyngeal (IX)	greater cornu of hyoid, lower part of body of hyoid bone		
4 & 6	superior laryngeal and recurrent laryngeal branch of vagus (X)	thyroid, cricoid, arytenoid, corniculate and cuneform cartilages		

## Structures derived from Arches

Arch	Nerve	Skeletal Structures	Muscles	Ligaments
1 (maxillary/mandibular)	trigeminal (V)	mandible, maxilla, malleus, incus		ant lig of malleus, sphenomandibular ligament
2 (hyoid)	facial (VII)	stapes, styloid process, lesser cornu of hyoid, upper part of body of hyoid bone		stylohyoid ligament
3	glossopharyngeal (IX)	greater cornu of hyoid, lower part of body of hyoid bone		
4 & 6	superior laryngeal and recurrent laryngeal branch of vagus (X)	thyroid, cricoid, arytenoid, corniculate and cuneform cartilages		

## Structures derived from Pouches

Each pouch is lined with endoderm and generates specific structures.

POUCH	Overall Structure	Specific Structures
1	tubotympanic recess	tympanic membrane, tympanic cavity, mastoid antrum, auditory tube
2	intratonsillar cleft	crypts of palatine tonsil, lymphatic nodules of palatine tonsil
3	inferior parathyroid gland, thymus gland	
4	superior parathyroid gland, ultimobranchial body	
5	becomes part of 4th pouch	

## Structures derived from Grooves

Only the **first groove** differentiates into an adult structure and forms part of the external acoustic meatus.

## Structures derived from Membranes

At the bottom of each groove lies the membrane which is formed from the contact region of ectodermal groove and endodermal pouch. Only the **first membrane** differentiates into an adult structure and forms the tympanic membrane.

## Terms

- palate - The roof of the mouth (oral cavity) a structure which separates the oral from the nasal cavity. Develops as two lateral palatal shelves which grow and fuse in the midline. Initially a primary palate forms with fusion of the maxillary processes with the nasal processes in early face formation. Later the secondary palate forms the anterior hard palate which will ossify and separate the oral and nasal cavities. The posterior part of the palate is called the soft palate (velum, muscular palate) and contains no bone. Abnormalities of palatal shelf fusion can lead to cleft palate. (More? Palate Development | Head | Head Abnormalities)
- palatogenesis - The process of palate formation, divided into primary and secondary palate development. (More? Palate Development | Head | Head Abnormalities)
- pharyngeal arch - (branchial arch, Greek, *branchial* = gill) These are a series of externally visible anterior tissue bands lying under the early brain that give rise to the structures of the head and neck. In humans, five arches form (1,2,3,4 and 6) but only four are externally visible on the embryo. Each arch has initially identical structures: an internal endodermal pouch, a mesenchymal (mesoderm and neural crest) core, a membrane (endoderm and ectoderm) and external cleft (ectoderm). Each arch mesenchymal core also contains similar components: blood vessel, nerve, muscular, cartilage. Each arch though initially formed from similar components will differentiate to form different head and neck structures. (More? | Head Development | Endocrine | Neural Crest)
- pharyngeal arch artery - Each early developing pharyngeal arch contains a lateral pair of arteries arising from the aortic sac, above the heart, and running into the dorsal aorta. later in development these arch arteries are extensively remodelled to form specific components of the vascular system. Pharyngeal Arch 1 arteries are mainly lost and forms part of maxillary artery. Pharyngeal Arch 2 arteries remains to form the stapedial arteries. Pharyngeal Arch 3 arteries forms the common carotid arteries, internal carotid arteries in the neck. Pharyngeal Arch 4 arteries will form part of aortic arch (left arch artery) and part right subclavian artery (right arch artery) Pharyngeal Arch 6 arteries form part of left pulmonary artery (left arch artery) and part of right pulmonary artery (right arch artery). (More? | Head Development | Cardiovascular)
- pharyngeal arch cartilage - Each early developing pharyngeal arch contains a horseshoe shaped band of cartilage that acts as a template and contributes to the development of head and neck bony and cartilagenous features, including the middle ear bones. Pharyngeal Arch 1 cartilage (Meckel,Â’s cartilage) dorsal ends form malleus and incus midpart forms ligaments (ant. malleus, sphenomandibular) ventral part forms mandible template. Pharyngeal Arch 2 cartilage (Reichert,Â’s cartilage) dorsal ends form stapes and Temporal bone styloid process, ventral part ossifies to form hyoid bone components, lesser cornu and superior body. Pharyngeal Arch 3 cartilage forms hyoid components, greater cornu and inferior part of hyoid. Pharyngeal Arch 4 and 6 cartilage forms laryngeal cartilages except epiglottis (from hypobranchial eminence). (More? Head Development | Middle Ear)
- pharyngeal arch nerve - Each early developing pharyngeal arch contains the developing cranial nerves, as a pair, within the arch mesenchyme. Each cranial nerve is numbered (roman numeral) in rostrocaudal sequence and also has a specific name. The cranial nerve within each arch often relates to the other structures formed from taht arch. Pharyngeal Arch 1 contains the trigeminal nerve (CN V, cranial nerve 5). Pharyngeal Arch 2 contains the facial nerve

- (CN VII, cranial nerve 7). Pharyngeal Arch 3 contains the glossopharyngeal nerve (CN IX, cranial nerve 9) Pharyngeal Arch 4 and 6 contains the Vagus (CN X cranial nerve 10), forming the adult superior laryngeal and recurrent laryngeal branches. (More? | Head Development | Neural | Neural Crest)
- pharyngeal arch pouch - An out-pocketing of the endoderm lined pharynx occurring between each developing pharyngeal arch. Each of the pharyngeal arch pouches contributes different components of the head and neck, either cavities or endocrine tissues. Pharyngeal Arch 1 pouch elongates to form tubotympanic recess tympanic cavity, mastoid antrum and auditory tube (Eustachian tube). Pharyngeal Arch 2 pouch forms the tonsillar sinus and is later mostly obliterated by palatine tonsil. Pharyngeal Arch 3 pouch forms the inferior parathyroid and thymus. Pharyngeal Arch 4 pouch forms the superior parathyroid, parafollicular cells of Thyroid. (More? Middle Ear | Thyroid | Parathyroid | Thymus | Endocrine | Head Development)
  - pharyngotympanic tube - (auditory tube, eustachian tube, otopharyngeal tube) A narrow canal connecting the middle ear space to the back of the oral cavity. The tube allows ventilation, protection and clearance for the middle ear cavity. Ventilation is the pressure equalization in the middle ear. Clearance is to allow fluid drainage from the middle ear. Embryonic origin is from the first pharyngeal pouch. In development, the canal is initially both horizontal, short and very narrow leading to poor drainage and easy blockage. (More? Middle Ear | Hearing | Hearing Abnormalities)
  - pharynx - (throat) Forms the initial segment of the upper respiratory tract divided anatomically into three regions: nasopharynx, oropharynx, and laryngopharynx (hypopharynx). Anatomically extends from the base of the skull to the level of the sixth cervical vertebra. (More? Respiratory System Development)

**2014 Course:** **Week 2** Lecture 1 Lecture 2 Lab 1 | **Week 3** Lecture 3 Lecture 4 Lab 2 | **Week 4** Lecture 5 Lecture 6 Lab 3 | **Week 5** Lecture 7 Lecture 8 Lab 4 | **Week 6** Lecture 9 Lecture 10 Lab 5 | **Week 7** **Lecture 11** Lecture 12 Lab 6 | **Week 8** Lecture 13 Lecture 14 | Lab 7 | **Week 9** Lecture 15 Lecture 16 Lab 8 | **Week 10** Lecture 17 Lecture 18 Lab 9 | **Week 11** Lecture 19 Lecture 20 Lab 10 | **Week 12** Lecture 21 Lecture 22 Lab 11 | **Week 13** Lecture 23 Lecture 24 Lab 12

**Student Projects** - Group 1 | Group 2 | Group 3 | Group 4 | Group 5 | Group 6 | Group 7 | Group 8 | Moodle (<http://moodle.telt.unsw.edu.au/course/view.php?id=9262>)

# Glossary Links

A | B | C | D | E | F | G | H | I | J | K | L | M | N | O | P | Q | R | S | T | U | V | W | X | Y | Z | Numbers | Symbols

Cite this page: Hill, M.A. (2014) Embryology *Lecture - Head Development*. Retrieved September 8, 2014, from [https://php.med.unsw.edu.au/embryology/index.php?title=Lecture\\_-\\_Head\\_Development](https://php.med.unsw.edu.au/embryology/index.php?title=Lecture_-_Head_Development)

What Links Here? ([http://php.med.unsw.edu.au/embryology/index.php?title=Special:WhatLinksHere/Lecture\\_-\\_Head\\_Development](http://php.med.unsw.edu.au/embryology/index.php?title=Special:WhatLinksHere/Lecture_-_Head_Development))

© Dr Mark Hill 2014, **UNSW Embryology** ISBN: 978 0 7334 2609 4 - UNSW CRICOS Provider Code No. 00098G

Retrieved from ‘[https://php.med.unsw.edu.au/embryology/index.php?title=Lecture\\_-\\_Head\\_Development&oldid=143695](https://php.med.unsw.edu.au/embryology/index.php?title=Lecture_-_Head_Development&oldid=143695)’

Categories: Head | 2014 | Science-Undergraduate | Pharyngeal Arch

- This page was last modified on 8 September 2014, at 14:34.
- This page has been accessed 8,063 times.